Bibliography

177195f38502fb0363b9268dece0b849.jpg (900×673). (n.d.). Retrieved September 27, 2020, from

<https://i.pinimg.com/originals/17/71/95/177195f38502fb0363b9268dece0b849.jpg>



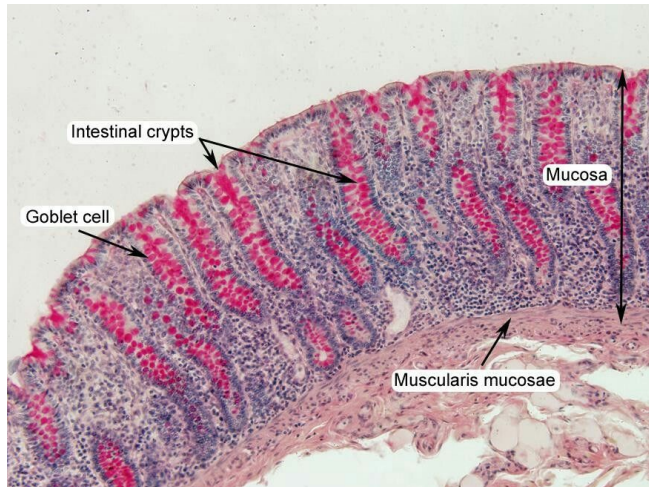

Azzouz, L. L., & Sharma, S. (2020). Physiology, Large Intestine. In *StatPearls*. StatPearls Publishing.

<http://www.ncbi.nlm.nih.gov/books/NBK507857/>

Benitez, J.-M., Meuwis, M.-A., Reenaers, C., Kemseke, C. V., Meunier, P., & Louis, E. (2013). Role of endoscopy, cross-sectional imaging and biomarkers in Crohn's disease monitoring. *Gut*, *62*(12),

1806–1816. <https://doi.org/10.1136/gutjnl-2012-303957>

BioExplorer. (2016, December 16). *Goblet Cells: Definition, Functions, Mucus Secretion & Diseases*.

Bio Explorer. <https://www.bioexplorer.net/goblet-cells.html/>

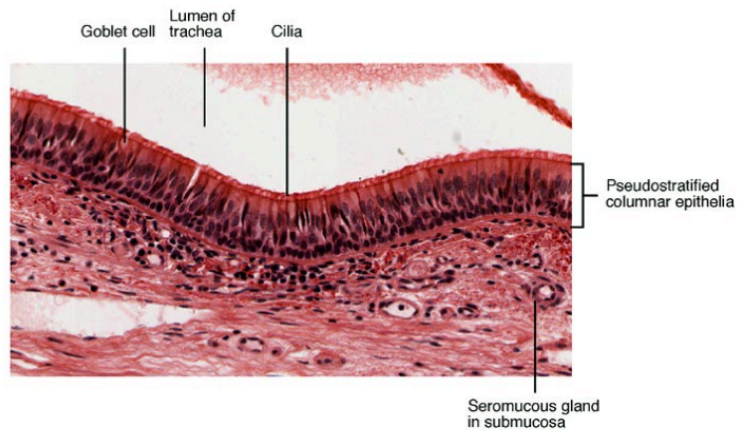

Byun, T. J., Han, D., Ahn, S. B., Cho, H. S., Eun, C. S., Ryu, J. S., & Oh, Y. H. (2009). Multiple colonic aphthoid ulcers caused by *Diphyllobothrium latum* infection. *Endoscopy*. <https://doi.org/10.1055/s-0029-1214733>

Chen, W., Lu, C., Hirota, C., Iacucci, M., Ghosh, S., & Gui, X. (2017). Smooth Muscle Hyperplasia/Hypertrophy is the Most Prominent Histological Change in Crohn's Fibrostenosing Bowel Strictures: A Semiquantitative Analysis by Using a Novel Histological Grading Scheme. *Journal of Crohn's and Colitis*, 11(1), 92–104. <https://doi.org/10.1093/ecco-icc/ijw126>

Cobblestone | *Natural Stone Veneers Inc.* (n.d.). Retrieved September 26, 2020, from <http://www.nsvi.com/products/fieldstone/cobblestone/>

Colon. (n.d.). Retrieved September 26, 2020, from http://medcell.med.yale.edu/histology/gi_tract_lab/colon.php



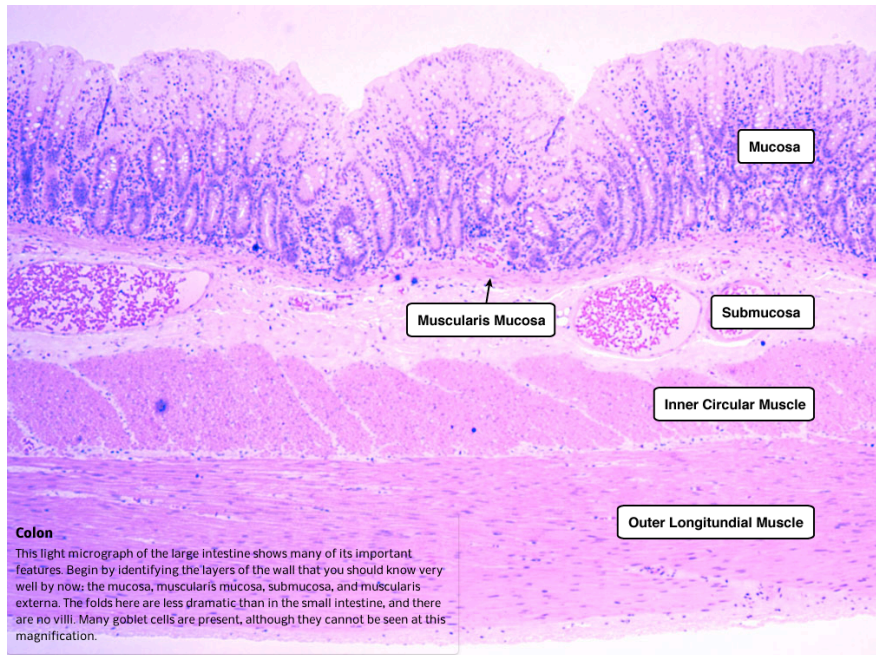

Crohn Disease—Gastrointestinal Disorders. (n.d.). Merck Manuals Professional Edition. Retrieved September 13, 2020, from <https://www.merckmanuals.com/professional/gastrointestinal-disorders/inflammatory-bowel-disease-ibd/crohn-disease>



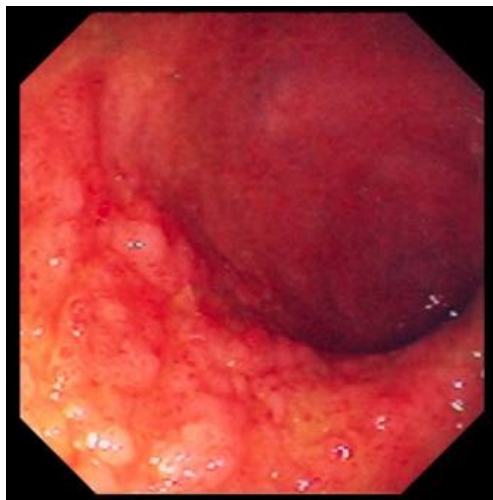

Crohns Disease | *Encyclopedia.com.* (n.d.). Retrieved September 13, 2020, from <https://www.encyclopedia.com/medicine/diseases-and-conditions/pathology/crohns-disease>

Crohn's Disease: Recognizing the Signs and Symptoms. (2017, February 7). INX Medical. <https://www.inxmedical.com/blog/crohns-disease-recognizing-the-signs-and-symptoms/>

Crohn's Disease Symptoms, Diet, Pictures, Drugs, Life Expectancy. (n.d.). EMedicineHealth.

Retrieved September 13, 2020, from

https://www.emedicinehealth.com/crohn_disease/article_em.htm

CROHN'S DISEASE-Gujarat Piles & Gastro Care Center, Udaipur. (n.d.). Retrieved September 25,

2020, from <https://www.gujaratpiles.com/crohn-s-disease/s17>

crohns_disease—Hopkins.pdf. (n.d.).

DiLauro, S., & Crum-Cianflone, N. F. (2010). Ileitis: When It is Not Crohn's Disease. *Current*

Gastroenterology Reports, 12(4), 249–258. <https://doi.org/10.1007/s11894-010-0112-5>

Fig. 7. Small intestine, surgical biopsy. Arrowheads, margin of goblet... (n.d.). ResearchGate.

Retrieved September 25, 2020, from [https://www.researchgate.net/figure/Small-intestine-surgical-](https://www.researchgate.net/figure/Small-intestine-surgical-biopsy-Arrowheads-margin-of-goblet-cell-mucin-staining-fig7-317486446)

[biopsy-Arrowheads-margin-of-goblet-cell-mucin-staining-fig7-317486446](https://www.researchgate.net/figure/Small-intestine-surgical-biopsy-Arrowheads-margin-of-goblet-cell-mucin-staining-fig7-317486446)

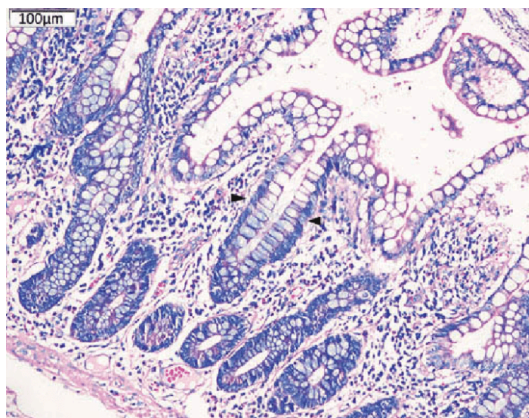

Figure 2a. Normal colonic histology slide. (n.d.). ResearchGate. Retrieved September 13, 2020, from

<https://www.researchgate.net/figure/a-Normal-colonic-histology-slide-fig4-315951310>



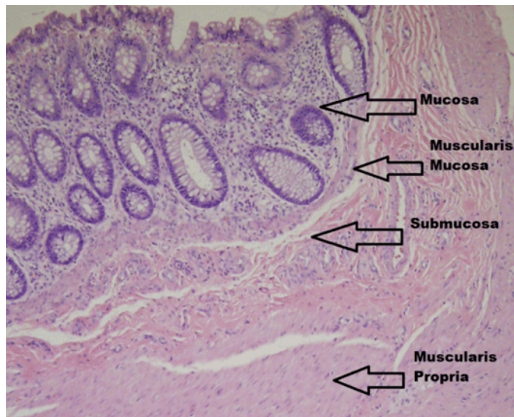

Gastrointestinal Tract—Colon Histology—Embryology. (n.d.). Retrieved September 25, 2020, from

[https://embryology.med.unsw.edu.au/embryology/index.php/Gastrointestinal Tract -](https://embryology.med.unsw.edu.au/embryology/index.php/Gastrointestinal%20Tract%20-%20Colon%20Histology)

Colon Histology



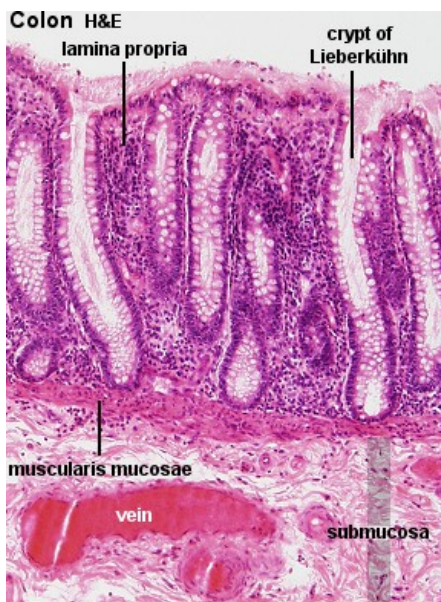

Geary, R. B., Richardson, A. K., Frampton, C. M., Dodgshun, A. J., & Barclay, M. L. (2010). Population-based cases control study of inflammatory bowel disease risk factors. *Journal of Gastroenterology and Hepatology*, 25(2), 325–333. <https://doi.org/10.1111/j.1440-1746.2009.06140.x>

Gecse, K., Khanna, R., Stoker, J., Jenkins, J. T., Gabe, S., Hahnloser, D., & D'Haens, G. (2013). Fistulizing Crohn's disease: Diagnosis and management. *United European Gastroenterology Journal*, 1(3), 206–213. <https://doi.org/10.1177/2050640613487194>

Goblet Cells. (n.d.). Retrieved September 25, 2020, from

<http://www.vivo.colostate.edu/hbooks/pathphys/topics/goblets.html>

Golder, W. A. (2009). The “creeping fat sign”—Really diagnostic for Crohn's disease? *International Journal of Colorectal Disease*, 24(1), 1–4. <https://doi.org/10.1007/s00384-008-0585-y>

Goldstein, N., & Dulai, M. (2006). Contemporary Morphologic Definition of Backwash Ileitis in Ulcerative Colitis and Features That Distinguish It From Crohn Disease. *American Journal of Clinical Pathology*, 126(3), 365–376. <https://doi.org/10.1309/UAXMW3428PGN9HJ3>

Hayashi, Y., Yamamoto, H., Taguchi, H., Sunada, K., Miyata, T., Yano, T., Arashiro, M., & Sugano, K.

(2009). Nonsteroidal anti-inflammatory drug-induced small-bowel lesions identified by double-balloon endoscopy: Endoscopic features of the lesions and endoscopic treatments for diaphragm disease. *Journal of Gastroenterology*, 44(S19), 57–63. <https://doi.org/10.1007/s00535-008-2277-3>

Karlitz, J. J., Li, S. T., Holman, R. P., & Rice, M. C. (2011). EBV-associated colitis mimicking IBD in an immunocompetent individual. *Nature Reviews Gastroenterology & Hepatology*, 8(1), 50–54.

<https://doi.org/10.1038/nrgastro.2010.192>

Large intestine | Definition, Location, Anatomy, Length, Function, & Facts. (n.d.). Encyclopedia

Britannica. Retrieved September 25, 2020, from [https://www.britannica.com/science/large-](https://www.britannica.com/science/large-intestine)

[intestine](https://www.britannica.com/science/large-intestine)



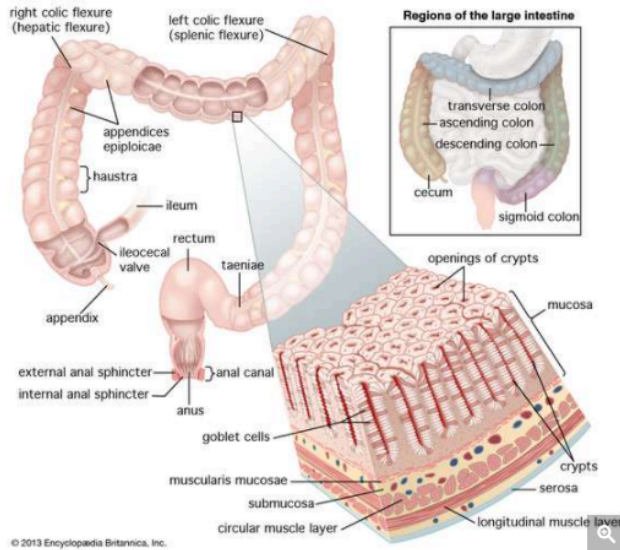

LIBRARY, G. P. (n.d.). *Crohn's disease, endoscopic view*—Stock Image—C033/9781. Science Photo Library. Retrieved September 25, 2020, from

<https://www.sciencephoto.com/media/822331/view/crohn-s-disease-endoscopic-view>



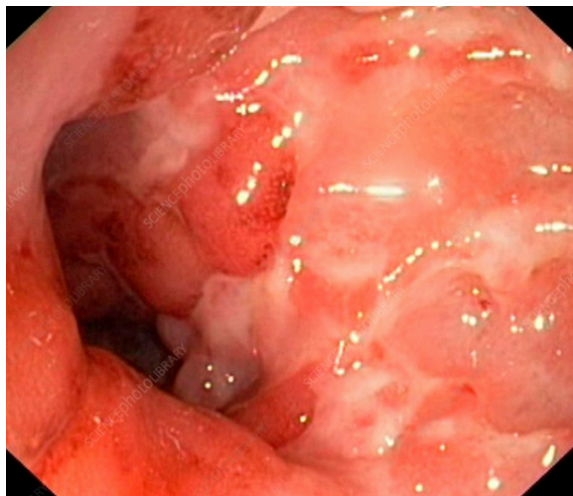

Neumann, H., Mönkemüller, K., Günther, C., Atreya, R., Vieth, M., & Neurath, M. F. (2011, November 24). *Advanced Endoscopic Imaging for Diagnosis of Crohn's Disease* [Review Article].

Gastroenterology Research and Practice; Hindawi. <https://doi.org/10.1155/2012/301541>



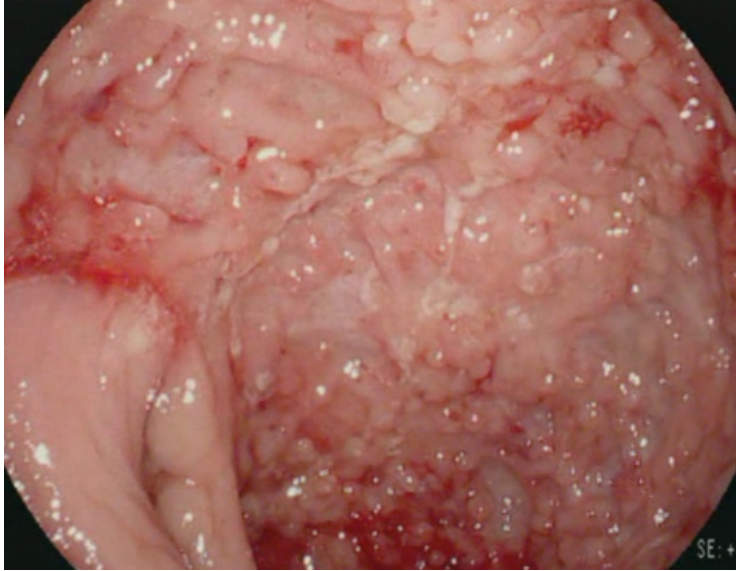

Ng, S. C., Shi, H. Y., Hamidi, N., Underwood, F. E., Tang, W., Benchimol, E. I., Panaccione, R., Ghosh, S., Wu, J. C. Y., Chan, F. K. L., Sung, J. J. Y., & Kaplan, G. G. (2017). Worldwide incidence and prevalence of inflammatory bowel disease in the 21st century: A systematic review of population-based studies. *The Lancet*, 390(10114), 2769–2778. [https://doi.org/10.1016/S0140-6736\(17\)32448-0](https://doi.org/10.1016/S0140-6736(17)32448-0)

OpenStax. (2013). 23.5 The Small and Large Intestines. In *Anatomy and Physiology*. OpenStax. <https://opentextbc.ca/anatomyandphysiology/chapter/23-5-the-small-and-large-intestines/>

Ph.D, K. M. (2020, June 9). Goblet Cells. *Biology Dictionary*. <https://biologydictionary.net/goblet-cells/>

Reference, G. H. (n.d.). *Crohn disease*. Genetics Home Reference. Retrieved September 13, 2020, from <https://ghr.nlm.nih.gov/condition/crohn-disease>

Schaffler, A. (2020, June 9). Goblet Cells. *Biology Dictionary*. <https://biologydictionary.net/goblet-cells/>

Schaffler, A. (2005). Creeping fat in Crohn's disease: Travelling in a creeper lane of research? *Gut*, 54(6), 742–744. <https://doi.org/10.1136/gut.2004.061531>

Scholars Portal. (n.d.). Retrieved September 25, 2020, from https://books-scholarsportal-info.myaccess.library.utoronto.ca/en/xml/chapter?id=/ebooks/ebooks1/lww/2010-10-18/1/01317194&chapterId=B01317194-DA2-CGROSS_FEATURES

Scholars Portal. (n.d.). Retrieved September 25, 2020, from https://books-scholarsportal-info.myaccess.library.utoronto.ca/en/xml/chapter?id=/ebooks/ebooks1/lww/2010-10-18/1/01317194&chapterId=B01317194-DA2-CGROSS_FEATURES

Scholars Portal. (n.d.). Retrieved September 25, 2020, from https://books-scholarsportal-info.myaccess.library.utoronto.ca/en/xml/chapter?id=/ebooks/ebooks1/lww/2010-10-18/1/01317194&chapterId=B01317194-DA2-CGROSS_FEATURES

Villous adenoma—Colon. (n.d.). MyPathologyReport.Ca. Retrieved September 25, 2020, from

<https://www.mypathologyreport.ca/villous-adenoma-colon/>

